

Case report

Open Access

Successful use of inhaled nitric oxide to decrease intracranial pressure in a patient with severe traumatic brain injury complicated by acute respiratory distress syndrome: a role for an anti-inflammatory mechanism?

Thomas J Papadimos*^{1,2}, Azedine Medhkour³ and Sooraj Yermal¹

Address: ¹Department of Anesthesiology, College of Medicine, University of Toledo, 3000 Arlington Avenue, Toledo, OH 43614, USA,

²Department of Anesthesiology, School of Medicine, University of Michigan, 1500 E. Medical Center Drive, Ann Arbor, MI 48109, USA and

³Department of Surgery, Division of Neurosurgery, College of Medicine, University of Toledo, 3000 Arlington Avenue, Toledo, OH 43614, USA

Email: Thomas J Papadimos* - thomas.papadimos@utoledo.edu; Azedine Medhkour - azedine.medhkour@utoledo.edu;

Sooraj Yermal - sooraj.yermal@utoledo.edu

* Corresponding author

Published: 17 February 2009

Received: 26 November 2008

Scandinavian Journal of Trauma, Resuscitation and Emergency Medicine 2009, **17**:5 doi:10.1186/1757-7241-17-5

Accepted: 17 February 2009

This article is available from: <http://www.sjtreem.com/content/17/1/5>

© 2009 Papadimos et al; licensee BioMed Central Ltd.

This is an Open Access article distributed under the terms of the Creative Commons Attribution License (<http://creativecommons.org/licenses/by/2.0>), which permits unrestricted use, distribution, and reproduction in any medium, provided the original work is properly cited.

Abstract

Use of inhaled nitric oxide in humans with traumatic brain injury and acute respiratory distress syndrome has twice previously been reported to be beneficial. Here we report a third case. We propose that INO may decrease the inflammatory response in patients with increased intracranial pressure caused by traumatic brain injury accompanied by acute respiratory distress syndrome thereby contributing to improved outcomes.

Background

Traumatic brain injury (TBI) affects 1.4 million Americans each year, which includes 1.1 million emergency department visits, 235,000 hospitalizations, and 50,000 deaths [1]. Approximately 5.3 million Americans are disabled with TBI [2] at a cost of \$60 billion annually [3].

In the face of severe pulmonary insufficiency, such as occurs in neurogenic pulmonary edema, pneumonia, and acute lung injury (ALI)/acute respiratory distress syndrome (ARDS) oxygen delivery to the brain may be compromised. To avert an increase in intracranial pressure (ICP) caused by severe TBI, i.e., Glasgow Coma Scale (GCS \leq 8), it has been recommended that the partial pressure of oxygen in arterial blood (PaO₂) be maintained at a minimum of 100 mm Hg [4], cerebral perfusion pressure be maintained between 60–70 mm Hg [5], and the

partial pressure of carbon dioxide in arterial blood (PaCO₂) be maintained at 32–35 mm Hg [6].

The release of cytokines [7] and neuropeptides [8] that injure the brain occurs in patients subjected to TBI. This inflammatory response causes the pulmonary system to be less tolerant to the stressors of ischemia-reperfusion and subsequent mechanical insults [9]. Massive brain injury may precipitate ventilator induced lung injury, thereby worsening the outcome. This may occur through neurogenic pulmonary edema [10], ventilator associated pneumonia [11], and/or ALI/ARDS [12] that may result from inflammatory activation of pneumatocyte type II cells [13]. This may occur through the initiation and migration of activated neutrophils into the lungs [14]. In our institution there have been 264 patients with a GCS \leq 8 over the past 36 months, 216 (81.8%) needed ventilator

support (tracheal intubation), 64 (29.6%) acquired ARDS, and of these, 22/64 (34.3%) died.

Over the past 9 years inhaled nitric oxide (INO) has been used twice in a severely head injured human with ALI/ARDS with success [15,16]. INO, delivered at 10–80 parts per million (ppm), is a very effective pulmonary vasodilator [17] and improves arterial oxygenation [18–22]. However, INO use may not only improve arterial oxygenation, but it may also provide potent anti-inflammatory effects [23]. Here we report a case of severe traumatic brain injury with dramatically elevated intracranial pressure in the setting of ARDS that successfully responded to use of INO that was used as an adjunct to traditional therapy.

Case presentation

A 37 year old male involved in a motor cycle accident (unhelmeted) was found unresponsive at the scene. His trachea was intubated at the scene, resuscitated with fluids, and transported to the University of Toledo Medical Center via air ambulance. The patient arrived with a blood pressure 186/96 mm Hg, heart rate 79 beats per minute, SpO₂ 90% on 1.0 FiO₂, and his Glasgow coma scale was 3. His pupils were round and equally reactive to light at 3 mm bilaterally. A right 9 French femoral venous sheath and a left femoral arterial catheter were placed on arrival. Complete blood count revealed hemoglobin 14.4 g/dl, hematocrit 41.8%, platelets 218,000/mm³, white blood cell count 19,800/mm³, sodium 143 meq/L, potassium 3.5 meq/L, chloride 109 meq/L, Carbon dioxide 26 mm Hg, blood urea nitrogen 12 mg/dl, creatinine 1.2 mg/dl, glucose 139 mg/dl, calcium 8.2 mg/dl, prothrombin time 15.8 seconds, international normalized ratio 1.2, albumin 3.4 g/dl, total bilirubin 0.9 mg/dl, alkaline phosphatase 64 IU/L, aspartate aminotransferase 57 IU/L, and alanine aminotransferase 43 IU/L. The initial arterial blood gas was pH 7.35, PaCO₂ 26 mm Hg, PaO₂ 60 mm Hg, HCO₃ 20 mmol/L, and base excess -5 mmol/L. The patient was given 10 mg vecuronium, and 25 grams of mannitol twice, intravenously. An electrocardiogram revealed a normal sinus rhythm, and the chest roentgenogram revealed bilateral pulmonary edema, a small left apical pneumothorax, multiple fractured ribs on the right, and a severely congested right lung field. His SpO₂ suddenly decreased to 78% with diminished breath sounds bilaterally, and bilateral chest tubes were placed with improvement of the SpO₂ to 90%. Subsequent computed tomography (CT) scan of the chest confirmed a left pneumothorax, that the right chest was filled with fluid (there was a question of aspiration), and the presence of bilateral pulmonary edema; CT of head demonstrated a left occipital fracture, multiple intraparenchymal hemorrhages, and a left subdural hematoma that was determined not to need surgical evacuation because of its size and minimal midline shift

(see CT scan figures 1, 2, 3); and the CT scan of the abdomen was negative.

He was transferred to the intensive care unit where a right internal jugular 9 French sheath was placed for introduction of a pulmonary artery catheter, as was an intracranial pressure monitor (Camino). His initial ICP and cerebral perfusion pressure were 37 mm Hg and 57 mm Hg, respectively, on ventilator settings of assist control (AC) 30 (respiratory rate was 34), positive end expiratory pressure (PEEP) of 0 (zero) mm Hg, tidal volume (Vt) 650 ml, FiO₂ 1.0, with an ABG of pH 7.28, PaCO₂ 44 mm Hg, PaO₂ 63 mm Hg, and HCO₃ 20 meq/L. The SpO₂ was 92%, the central venous pressure was 12 mm Hg, and the lactate was 8.5 mmol/L (which improved with further resuscitation).

Over the next seven days the patient's pulmonary status deteriorated and severe ARDS became manifest in the face of continued high ICP despite intensive intervention. On the morning of the seventh hospital day a critical point was reached. The ICP spiked to 70 mm Hg and remained over 50 mm Hg for greater than 2 minutes notwithstanding the use of mannitol, furosemide, hyperventilation, sedation, and paralysis, although these efforts maintained the CPP from 47–77 mm Hg. This high ICP occurred in the face of hypoxia and acidemia; ABG of pH 7.33, PaCO₂ 50 mm Hg, PaO₂ 54 mm Hg, base excess 0.1 mmol/L, and HCO₃ 26 meq/L while ventilated on AC 50 with Vt 500 ml, PEEP 7 cm H₂O, and FiO₂ 1.0. The cardiac output was 11 liters/minute, and the cardiac index was 4.9 liters/minute/m². The PEEP was raised to 17 cm H₂O incrementally, while at the same time carefully evaluating ICP, peak inspiratory and plateau pressures, and oxygenation, in an effort to increase the PaO₂ to an acceptable level (a goal of PaO₂ 100 mm Hg). In view of the fact that maximized ventilator settings, adequate sedation, paralysis, and inhalational therapies (albuterol and ipratropium) had neither improved the patient's intracranial pressures, nor his oxygenation, use of INO was implemented specifically to improve oxygenation and thereby decrease ICP. INO was instituted at 20 ppm. In a period of 35 minutes the ICP decreased to 15 mm Hg and PaO₂ improved; ABG pH 7.35, PaCO₂ 49 mm Hg, PaO₂ 86 mm Hg, BE 0.7, and HCO₃ 27 meq/L on the same ventilator settings. Over 6 hours the PEEP was weaned to 11 cm H₂O and the PaO₂ remained at 90 mm Hg with the ICP ranging from 15–29 mm Hg. After 24 hours of INO at 20 ppm the ICP ranged from 12–20 mm Hg and the ABG was pH 7.47, PCO₂ 43 mm Hg, PaO₂ 165 mm Hg, BE 7.1 and HCO₃ 31 meq/L on AC 45, Vt 550, FiO₂ 95% and PEEP of 8 mm Hg. The INO was weaned over several days (there was no evidence of methemoglobinemia). The patient was discontinued from mechanical ventilation on hospital day 30. CT scan demonstrated no mass effect, but atrophy and hypoden-

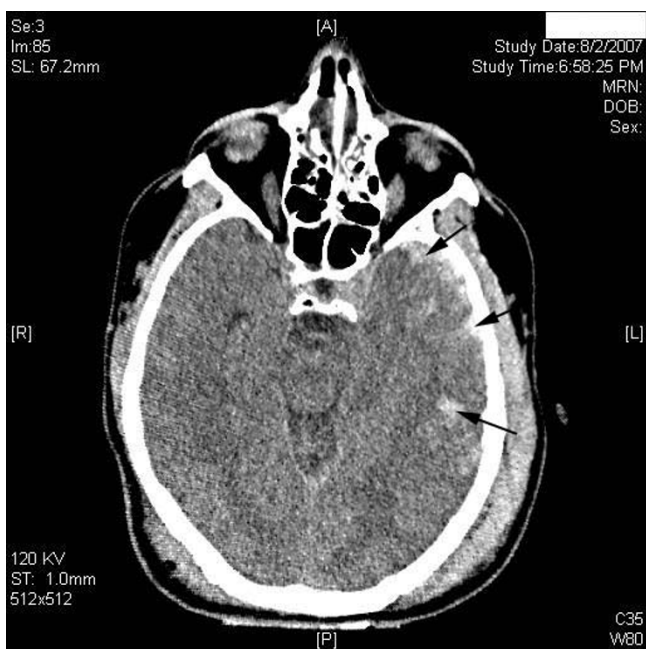

Figure 1
Computed tomography scan at the level of the mid-brain. Multiple contusions involving the left temporal lobe are evident (arrows). A = anterior; P = posterior; L = left; R = right.

sity of the left temporal lobe. He was discharged to a rehabilitative traumatic brain injury unit on hospital day 34. Although he could follow commands, he had post-traumatic amnesia, a right hemiparesis, and moderate-severe cognitive, linguistic and language defects.

Discussion

The patient's critically elevated ICP did not respond to traditional, aggressive neurointensive care modalities alone, but the addition of INO to these interventions was associated with a significant decrease in ICP that was life-saving. This patient's decrease in ICP could have occurred for several reasons. First, the occurrence of pulmonary vasodilation could have created a "sink" effect in which such vasodilation simply allowed more of the blood volume to remain in the thorax or to drain from the cerebral circulation to the thorax. Also, pulmonary vasodilation and increased PEEP (with an FiO₂ of 1.0) could have provided improved oxygenation to the brain thus decreasing the ICP. In infants, however, there is evidence of increased cerebral blood flow with INO [24], thus potentially increasing ICP. Finally, while INO is a potent pulmonary vasodilator, and has been thought to remain only in the pulmonary system because it degrades quickly in vivo [17], it may act downstream (NO delivery beyond the lungs) to improve other organs through anti-inflammatory mechanisms [23]. The intriguing alternative of an

anti-inflammatory extra-pulmonary delivery deserves further exploration.

The red blood cell (RBC) is now hypothesized to be the deliverer of nitric oxide (NO), not the consumer of NO [25]. NO reacts with heme iron and with cysteine (Cys)-93 on the hemoglobin β-sub unit [26]. NO reactions with heme iron will cause NO's inactivation, but S-nitrosylation of Cys-93 makes hemoglobin a carrier of NO bioactivity [27]. Also, an increase in S-nitrosothiol proteins occurs in sepsis (including RBC S-nitrosothio-hemoglobin and hemoglobin [Fe]NO) [28,29]. This accumulation of hemoglobin [Fe]NO as a 5-coordinate α-heme NO does not allow NO release to the Cys-β93 residue. Delivery of oxygen occurs without extensive vasodilation because of the dissociation of oxygen from the 5-coordinate α-heme-NO [30]. Thus, according to Goldfarb and Cinel, NO excess that interacts with hemoglobin will lead to products that prevent NO toxicity [31]. They also point out that S-nitrosylated albumin can transport NO bioactivity downstream to other organs [31] and that NO stabilized through hemoglobin, or other proteins through reversible S-nitrosylation, may be the manner in which NO extrapulmonary effects get downstream [31].

INO and glucocorticoid regulation is also of importance in sepsis and in TBI. Da et al demonstrated that glucocorticoid receptor (GR) up-regulation decreased the inflammatory response in a porcine model of sepsis using INO in combination with glucocorticoids (neither intervention worked well alone) [24]. However, contrary to Da et al, some animal models demonstrate that up-regulation of GR is neurotoxic [32-35]. After a cortical injury in these models, the rat hippocampus underwent cell loss because of an acute elevation of glucocorticoids. This model of GR up-regulation was considered detrimental [32]. A GR blocking agent, RU486 (mefepristone), though, was shown to be useful in this type of injury [34]. Therefore, there may be neuroprotection afforded to those with TBI due to down-regulation by GR causing a low adrenocorticotropin (ACTH) level. This has been borne out in animals that underwent fluid percussion injury; their hypothalamic mRNA expression was increased [36]. High levels of total serum cortisol, ACTH, and catecholamines are present early in TBI [37,38], but a low plasma ACTH concentration in early TBI is associated with a better chance of intensive care unit (ICU) survival [39,40].

It may be that patients with TBI have adaptive down-regulation as demonstrated by Lee et al in an animal model in which cortical GR expression was down-regulated after 6 hours of injury in the ischemic cortex, and after 24 hours in the non-ischemic cortex in rats [41], indicating an attempt at neuroprotection. In humans such down-regulation has been demonstrated, but it may take a longer

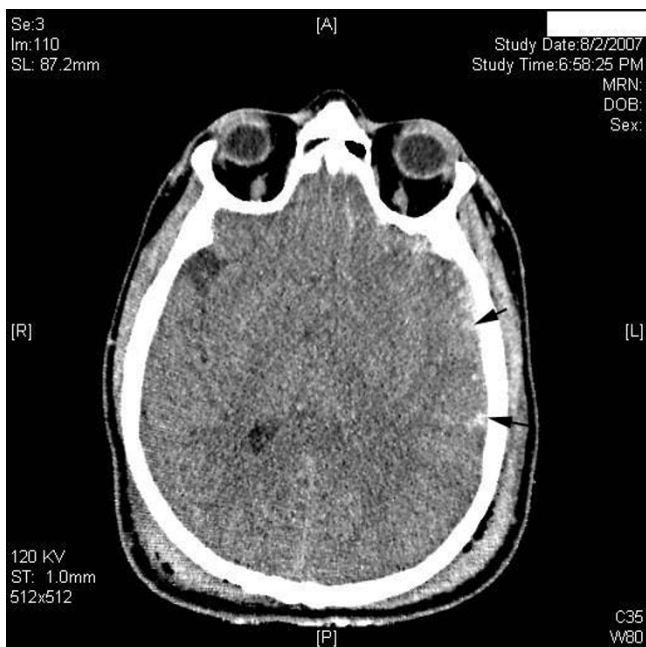

Figure 2
Computed tomography scan at the level of the orbits. Punctiform contusions involving the left temporal and frontal lobes with effacement of the left occipital horn are demonstrated (arrows). A = anterior; P = posterior; L = left; R = right.

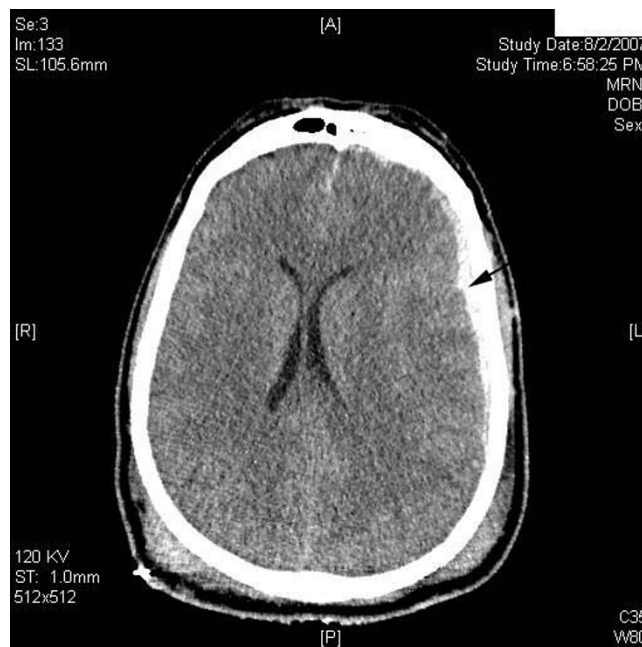

Figure 3
Computed tomography scan at the level of the lateral ventricles. There is a thin layer of acute subdural hematoma identified on the left with a minimal midline shift (arrow). A = anterior; P = posterior; L = left; R = right.

time [39]. Past studies have confirmed that the hippocampus is, indeed, involved in hypothalamic-pituitary-adrenal axis inhibition [42-44]. Stimulation of the hippocampus lowers glucocorticoid release in rats and humans [45,46], whereas hippocampal lesions increase corticosterone and corticotropin release in rats [47-50]. This probably occurs secondary to a damaged hippocampus, which will increase paraventricular corticotropin releasing hormone and arginine vasopressin gene expression resulting in an increase of ACTH [51-53].

INO reaching the central nervous system may allow GR in the brain to be downregulated. Aaltoren et al have shown that pigs with meconium aspiration have hippocampal neuronal injury [54]. However, when INO is administered to pigs with meconium aspiration, neuronal injury to the hippocampus is inhibited [55]. This occurs through diminished oxidation of DNA in the hippocampus and is accompanied by decreased levels of glutathione (a biomarker of oxidative stress) [55].

It is possible that INO moving downstream may be delivered to the brain and cause GR expression in the brain/hippocampus to be muted. This would produce a neuro-protective effect while at the same time allowing the rest of the body to up-regulate GR in response to steroids and

INO administration thereby assisting the body in its efforts at combating inflammation.

The use of INO in this report was for emergent and compassionate use in the setting of critically elevated intracranial pressure accompanied by ARDS, hypoxemia, and high PEEP. The patient's spouse was fully informed of the reasons for the use of INO and the potential consequences. The institutional ethics committee was not consulted for use of INO in this situation because of the compressed time-line for decision-making and intervention. However, after the event members of the ethics committee and the institutional review board were consulted regarding the continued use of INO in this case and similar situations in the future.

Conclusion

INO in humans with TBI and ARDS has now been used successfully on three occasions to improve outcomes. Although it has also been shown to be effective in hippocampal preservation and in decreasing inflammation in animals, any hypothesis regarding humans arising from our observations should be tested in rigorously designed experimental and clinical studies.

Consent

The corresponding author received consent from the patient's wife (next of kin) for publication of this report.

Competing interests

The authors declare that they have no competing interests.

Authors' contributions

TJP cared for the patient and participated in all portions of the paper, AM cared for the patient and participated in the case report section, SY participated in the case report section.

References

- Murray CJ, Lopes AD: *Global Health Statistics* Geneva: World Health Organization; 1996.
- Thurman D, Alverson C, Dunn K, Guerrero J, Sniezek J: **Traumatic brain injury in the United States: a public health perspective.** *J Head Trauma Rehabil* 1999, **14**:602-615.
- Finkelsein E, Corso P, Miller T: *The incidence and economic burden of injuries in the United States* New York: Oxford University Press; 2006.
- Cohen SM, Marion DW: **Traumatic Brain Injury.** In *Textbook of Critical Care* Edited by: Fink MP, Abraham E, Vincent J-L, Kochanek PM. Philadelphia: Elsevier; 2005:377-385.
- Rosner MJ, Rosner SD: **Cerebral perfusion in head injury.** In *Intracranial Pressure VIII* Edited by: Avezaat CJJ, van Eindhoven JHM, Maas AIR. Berlin: Springer-Verlag; 1993:540-545.
- Stocchetti N, Maas AIR, Chierogato A, Plas AA van der: **Hyperventilation in head injury: a review.** *Chest* 2005, **127**:1812-1827.
- Moranti-Kossmann MC, Rancan M, Stahel PF, Kossmann T: **Inflammatory response in acute brain injury: a double-edged sword.** *Curr Opin Crit Care* 2002, **8**:101-105.
- Rall JM, Matslievich DA, Dash PK: **Comparative analysis of mRNA levels in the frontal cortex and the hippocampus in the basal state and in response to experimental brain injury.** *Neuropathol Appl Neurobiol* 2003, **29**:18-131.
- Lopes-Aguilar J, Villagra Ana, Bernabe F, Murias G, Piacentini E, Real J, Fernandez-Segoviano P, Romero PV, Hotchkiss JR, Blanch L: **Massive brain injury enhances lung damage in an isolated lung model of ventilator-induced injury.** *Crit Care Med* 2005, **33**:1077-1083.
- Zygun DA, Kortbeek JB, Fick GH, Laupland KB, Doig CJ: **Non-neurologic organ dysfunction in severe traumatic brain injury.** *Crit Care Med* 2005, **33**:654-660.
- Zygun DA, Zuege DJ, Boiteau PJ, Laupland KB, Henderson EA, Kortbeek J, Doig CJ: **Ventilator-associated pneumonia in severe traumatic brain injury.** *Neurocrit Care* 2006, **5**:108-114.
- Holland MC, Mackersie RC, Morabito D, Campbell AR, Kivett VA, Patel R, Erickson VR, Pittet JF: **The development of acute lung injury is associated with worse neurologic outcome in patients with severe traumatic brain injury.** *J Trauma* 2003, **55**:106-111.
- Yildirim E, Kaptanoglu E, Ozisik K, Beskonakli E, Okutan O, Sargon MF, Kilinc K, Sakinci U: **Ultrastructural changes in pneumocyte type II cells following traumatic brain injury in rats.** *Eur J Cardiothorac Surg* 2004, **25**:523-529.
- Strieter RM, Kunkel SL: **Acute Lung Injury: the role of cytokines in the elicitation of neutrophils.** *J Invest Med* 1994, **42**:640-651.
- Peillon D, Jault V, Le Vavasseur O, Bellanger-Depagne JJ, Combe C: **Effet du monoxyde d'azote inhale chez une patiente atteinte d'hypertension intracranienne.** *Ann Fr Anesth Reanim* 1999, **18**:225-229.
- Vavilala MS, Roberts JS, Moore AE, Newell DW, Lam AM: **The influence of inhaled nitric oxide on cerebral blood flow and metabolism in a child with traumatic brain injury.** *Anesth Analg* 2001, **93**:351-353.
- Griffiths MJD, Evans TW: **Inhaled nitric oxide therapy in adult.** *N Eng J Med* 2005, **353**:2683-2695.
- Herridge MS, Cheung AM, Tansy CM, Matte-Martyn A, Diaz-Granados N, Al-Saidi F, Cooper AB, Guest CB, Mazer CD, Mehta S, Stewart TF, Barr A, Cook D, Slutsky AS: **One year outcomes in survivors of the acute respiratory syndrome.** *N Eng J Med* 2003, **348**:683-693.
- Rubenfeld GD, Caldwell E, Peabody E, Weaver J, Martin DP, Neff M, Stern EJ, Hudson LD: **Incidence and outcomes of acute lung injury.** *N Eng J Med* 2005, **353**:1685-1693.
- Herridge MS, Angus DC: **Acute Lung Injury – affecting many lives.** *N Eng J Med* 2005, **353**:1736-1738.
- Linde-Zwirble WT, Clermont G, Coleman MB, Brodack S, Angus DC: **Incidence of ARDS in the US, Europe, and Japan.** In *Proceedings of the 9th European Congress in Intensive Care Medicine* Edited by: Bennet D. Bologna, Italy: Moduzzi Editore; 1996:243-246.
- Abman SH, Greibel JL, Parker DK, Schmidt JM, Swanton D, Kinsella JP: **Acute effects of inhaled nitric oxide in children with severe hypoxemic respiratory failure.** *J Pediatr* 1994, **124**:881-888.
- Da J, Chen L, Hedenstierna G: **Nitric oxide up-regulates the glucocorticoid receptor and blunts the inflammatory reaction in porcine endotoxin sepsis.** *Crit Care Med* 2006, **35**:26-32.
- Day RW: **Cerebral blood flow velocity acutely decreases in newborns who respond to inhaled nitric oxide.** *Am J Perinatol* 2001, **13**:185-194.
- Gow AJ: **The biological chemistry of nitric oxide as it pertains to the extrapulmonary effects of inhaled nitric oxide.** *Proc Am Thorac Soc* 2006, **3**:150-152.
- Luchsinger BP, Rich EN, Gow AJ, Andrew J, Williams EM, Stamler JS, Singel DJ: **Routes to S-nitroso-hemoglobin formation with heme redox and preferential reactivity in the B subunits.** *Proc Nat Acad Sci USA* 2003, **100**:461-466.
- Robinson JM, Lancaster JR: **Hemoglobin-mediated, hypoxia-induced vasodilation via nitric oxide: mechanism(s) and physiological versus pathological relevance.** *Am J Respir Cell Mol Biol* 2005, **32**:257-261.
- Kosaka H, Watanabe M, Yoshihara H, Harada N, Shiga T: **Detection of nitric oxide production in lipopolysaccharide-treated rats by ESR using carbon monoxide hemoglobin.** *Biochem Biophys Res Commun* 1992, **184**:1119-1124.
- Jourd'heuil D, Gray L, Grisham MB: **S-nitrosothiol formation in blood of lipopolysaccharide-treated rats.** *Biochem Biophys Res Commun* 2000, **273**:22-26.
- Doctor A, Platt R, Sheram ML, Eischeid A, McMahon T, Maxey T, Doherty J, Axelrod M, Kline J, Gurka M, Gow A, Gaston B: **Hemoglobin conformation couples erythrocyte S-nitrosothiol content to O2 gradients.** *Proc Nat Acad Sci USA* 2005, **102**:5709-5714.
- Goldfarb RD, Cinel I: **Inhaled nitric oxide therapy for sepsis: more than just lung.** *Crit Care Med* 2007, **35**:290-291.
- McCullers DL, Herman JP: **Adrenocorticosteroid receptor blockade and excitotoxic challenge regulated adrenocorticosteroid receptor mRNA levels in the hippocampus.** *J Neurosci Res* 2001, **64**:277-283.
- McCullers DL, Sullivan PG, Scheff SW, Herman JP: **Traumatic brain injury regulates adrenocorticosteroid receptor mRNA levels in rat hippocampus.** *Brain Res* 2002, **947**:41-49.
- McCullers DL, Sullivan PG, Scheff SW, Herman JP: **Mifepristone protects CA1 hippocampal neurons following traumatic brain injury in rat.** *Neuroscience* 2002, **109**:219-230.
- Herman JP, Seroogy K: **Hypothalamic-pituitary-adrenal axis, glucocorticoids, and neurologic disease.** *Neurol Clin* 2006, **24**:461-481.
- Grundy J, Harbuz MS, Jessop DS, Lightman SL, Sharples PM: **The hypothalamo-pituitary-adrenal axis response to experimental traumatic brain injury.** *J Neurotrauma* 2001, **18**:1373-1381.
- Bondanelli M, Ambrosio M, Zatelli MC, De Marinis L, deligi Uberti EC: **Hypopituitarism after traumatic brain injury.** *Eur J Endocrinol* 2005, **152**:679-691.
- Berge G Van den: **Novel insights into the neuroendocrinology of critical illness.** *Eur J Endocrinol* 2000, **143**:1-13.
- Llompert-Pou JA, Raurich JM, Ibanez J, Burguera B, Barcelo A, Ayes-taran JI, Perez-Barcelona I: **Relationship between plasma adrenocorticotropic hormone and intensive care unit survival in early traumatic brain injury.** *J Trauma* 2007, **62**:1457-1461.
- Koiv L, Merisalo E, Zilmer K, Tomberg T, Kaasik AE: **Changes of sympatho-adrenal and hypothalamo-pituitary-adrenocortical system in patients with head injury.** *Acta Neurol Scand* 1997, **96**:52-58.
- Lee BH, Wen TC, Rogido M, Sola A: **Glucocorticoid receptor expression in the cortex of the neonatal rat brain with and without focal ischemia.** *Neonatology* 2007, **91**:12-19.
- Herman JP, Cullinan WE: **Neurocircuitry of stress: central control of the hypothalamo-pituitary-adrenal axis.** *Trends Neurosci* 1997, **20**:78-84.

43. Jacobson L, Sapolsky RM: **The role of the hippocampus in feedback regulation of the hypothalamic-pituitary-adrenocortical axis.** *Endocr Rev* 1991, **12**:118-134.
44. Sapolsky RM, Krey LC, McEwan BS: **The neuroendocrinology of stress and aging: the glucocorticoid cascade hypothesis.** *Endocr Rev* 1986, **7**:284-301.
45. Dunn JD, Orr SE: **Differential plasma corticosterone responses to hippocampal stimulation.** *Exp Brain Res* 1984, **54**:1-6.
46. Rubin RT, Mandell AJ, Crandall PH: **Corticosteroid responses to limbic stimulation in man: localization of stimulation sites.** *Science* 1966, **153**:767-768.
47. Fendler K, Karmos G, Telegdy G: **The effect of hippocampal lesion on pituitary-adrenal function.** *Acta Physiol Acad Sci Hung* 1961, **20**:293-297.
48. Knigge KM: **Adrenocortical response to stress in rats with lesions in hippocampus and amygdala.** *Proc Soc Exp Biol Med* 1961, **108**:18-21.
49. Knigge KM, Hays M: **Evidence of inhibitive role of hippocampus in neural regulation of ACTH release.** *Proc Soc Exp Biol Med* 1963, **114**:67-69.
50. Sapolsky RM, Krey LC, McEwan BS: **Glucocorticoid-sensitive hippocampal neurons are involved in terminating the adrenocortical response.** *Proc Natl Acad Sci USA* 1984, **81**:6174-6177.
51. Herman JP, Cullinan WE, Morano MI, Akil H, Watson SJ: **Contribution of the ventral subiculum to inhibitory regulation of the hypothalamic-pituitary-adrenocortical axis.** *J Neuroendocrinology* 1995, **7**:475-482.
52. Herman JP, Cullinan WE, Young EA, Akil H, Watson SJ: **Selective forebrain fiber tract lesions implicate ventral hippocampal structures in tonic regulation of paraventricular nucleus CRH and AVP mRNA expression.** *Brain Res* 1992, **592**:228-238.
53. Herman JP, Schafer MK, Young EA, Thompson R, Douglass J, Akil H, Watson SJ: **Evidence for hippocampal regulation of neuroendocrine neurons of the hypothalamic-pituitary-adrenocortical axis.** *J Neurosci* 1989, **9**:3072-3082.
54. Aaltonen M, Soukka H, Halkila L, Kalimo H, Holopainen IE, Kaapa PO: **Meconium aspiration induces neuronal injury in piglets.** *Acta Paediatr* 2005, **94**:1468-1475.
55. Aaltonen M, Soukka H, Halkola L, Jalonen J, Kalimo H, Holopainen IE, Kaapa P: **Inhaled nitric oxide treatment inhibits neuronal injury after meconium aspiration in piglets.** *Early Hum Dev* 2007, **83**:77-85.

Publish with **BioMed Central** and every scientist can read your work free of charge

"BioMed Central will be the most significant development for disseminating the results of biomedical research in our lifetime."

Sir Paul Nurse, Cancer Research UK

Your research papers will be:

- available free of charge to the entire biomedical community
- peer reviewed and published immediately upon acceptance
- cited in PubMed and archived on PubMed Central
- yours — you keep the copyright

Submit your manuscript here:
http://www.biomedcentral.com/info/publishing_adv.asp

